

ISSN: 2456-2912 VET 2024; 9(3): 362-363 © 2024 VET www.veterinarypaper.com Received: 15-03-2024 Accepted: 21-04-2024

C Inbaraj

Assistant Professor, Department of Veterinary Medicine, Veterinary College and Research Institute, TANUVAS, Chennai, Tamil Nadu, India

R Vivekanandhan

Assistant Professor, Department of Veterinary Medicine, Veterinary College and Research Institute, TANUVAS, Chennai, Tamil Nadu, India

S Vinothraj

Assistant Professor, Department of Veterinary Medicine, Veterinary College and Research Institute, TANUVAS, Chennai, Tamil Nadu, India

L Arun

Assistant Professor, Department of Veterinary Medicine, Veterinary College and Research Institute, TANUVAS, Chennai, Tamil Nadu, India

P Ravi

Assistant Professor, Department of Veterinary Medicine, Veterinary College and Research Institute, TANUVAS, Chennai, Tamil Nadu, India

G Senthilkumar

Assistant Professor, Department of Veterinary Medicine, Veterinary College and Research Institute, TANUVAS, Chennai, Tamil Nadu, India

P Kumaravel

Assistant Professor, Department of Veterinary Medicine, Veterinary College and Research Institute, TANUVAS, Chennai, Tamil Nadu, India

Corresponding Author: C Inbaraj

Assistant Professor, Department of Veterinary Medicine, Veterinary College and Research Institute, TANUVAS, Chennai, Tamil Nadu, India

International Journal of Veterinary Sciences and Animal Husbandry



Diagnosis and management of pneumonic pasteurellosis in a sheep farm: A case study

C Inbaraj, R Vivekanandhan, S Vinothraj, L Arun, P Ravi, G Senthilkumar and P Kumaravel

Abstract

A Eight month old Mecheri sheep was found dead by the farm owner on November – 2022 in his farm which is located at thirumoorthi hills, Udumalpet, Tiruppur district. Six sheep were showing the signs of cough, purulent nasal discharge and facial edema on the same day. Clinical examination of affected animals were showing fever (104^{0} F), congested mucous membrane, tachycardia and tachypnoea. On post – mortem examination of dead animal - trachea was filled with frothy exudate, congested and firm lung lobes were observed. The samples (Impression smear and sterile swab) were taken from trachea and bronchi and staining revealed bipolar organism. It was confirmed as *Mannheimia haemolytica* by culture. All the Sheep (120) in the farm including healthy and diseased were treated with Inj. Tilmicosin 10mg/kg BW S/C and repeated three days apart as a therapeutic and prophylactic management. Diseased sheep were recovered uneventfully healthy sheep were not showing any signs of respiratory illness after a week.

Keywords: Sheep, pasteurellosis, Tilmicosin

Introduction

Pneumonia refers to the inflammations of the pulmonary parenchyma, bronchi and bronchioles. Pneumonic pasteurellosis caused by *Manhemia haemolytica*, its coming under the family of Pasteurellaceae (Abera and Mossie 2023) ^[1]. It's a common commensal of the tonsils and nasopharyngeal microflora of healthy sheep and goats and its becomes pathogenic in immunocompromised animal that causes cranioventral bronchopneumonia in sheep and goats of all ages worldwide. The organisms are small Gram-negative bacillus with bipolar staining. It causes high mortality and major economic loses for sheep farmers (Chakraborty *et al.*, 2014) ^[3]. The main signs and symptoms are facial edema, dyspnoea, fever, depression, anorexia, coughing, oronasal discharge, and increased or abnormal lung sounds (Hussain *et al.* 2017) ^[4]. Pneumonia may be observed in conjunction with increased septicaemia, polyarthritis, meningitis and mastitis in the herd. Early identification of the disease and introduction of effective antimicrobial treatment is necessary. Treatment is frequently unrewarding unless begun early in the disease process because of rapid progression of lung damage and release of endotoxin. (Brooks, 2022)^[2].

History, Observation and Diagnosis

A Eight month old Mecheri sheep was found dead by the farm owner on November – 2022 (post monsoon season) in his own farm which is located at thirumoorthi hills, Udumalpet, Tiruppur district. Six sheep were showing the signs of persistent cough, purulent nasal discharge (Bilateral) and facial edema on the same day. Clinical examination of affected animals were showing fever (104^{0} F), congested conjunctival mucous membrane, tachycardia (106 bpm) and tachypnea (52/min) with exaggerated lung sound on auscultation (Reddy *et al.* 2018)^[7]. Post – mortem examination was performed in dead animal and it was showing that trachea filled with frothy exudate, congested and firm cranio-ventral lung lobe. The samples (Impression smear and sterile swab) were taken from trachea and bronchi of the dead animal and blood samples were taken from affected animals. Laboratory results were showing bipolar organism and gram negative coccobacilli (Abera and Mossie 2023 & Reddy *et al.*, 2018)^[1,7].

Impression smears shows bipolar (Plate - 1) staining organism with methylene blue. It was confirmed as *Mannheimia haemolytica* by culture. Pin point pink colonies on mackonkey agar (Plate - 2). Based on the diagnosis all sheep were treated.

Treatment and Discussion

Based on the diagnosis it was confirmed as Pneumonic pasteurellosis caused by Manhemia haemolytica and treated with Tilmicosin @ 10 mg/kg S/C repeated three days apart (Kabeta et al. 2015)^[5]. Inj. Dexamethasone @ 0.2 mg/kg I/M and Inj. Chlorepheneramine maleate 0.2 mg/kg I/M as supportive therapy for Lower respiratory infection. After a week no sheep were showing the signs of pneumonia. Broad antibiotics like Oxytetracycline spectrum Sulphatrimethoprim are recommended as an initial therapy. After confirmation tilmicosin is effective and it's a drug of choice for pneumonic pasteurellosis than other broad spectrum antibiotics. (Kabeta et al. 2015)^[5]. Recent studies indicate the use of gamma-irradiated vaccine showed better protective effect when compare to formalin killed vaccines (Melaku et al. 2019)^[9].

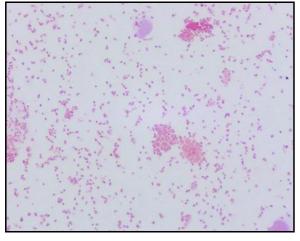

Plate 1: Gram negative coccobacilli with bipolar

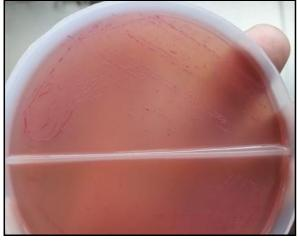

Plate 2: Pin point pink colonies on mackonkey agar

Conclusion

In conclusion, the case of pneumonic pasteurellosis in Mecheri sheep, occurring post-monsoon in Thirumoorthi Hills, Udumalpet, Tiruppur district, underscored the severity of respiratory infections in livestock. Clinical symptoms, post-mortem findings, and laboratory results confirmed Mannheimia haemolytica as the causative agent. Treatment with Tilmicosin, supported by adjunct therapies, proved effective in resolving symptoms within a week. Notably, Tilmicosin emerged as the preferred choice over broadspectrum antibiotics, highlighting its efficacy in managing pneumonic pasteurellosis. Additionally, recent research advocates for the use of gamma-irradiated vaccines for better protection, suggesting advancements in preventive strategies against such infections in sheep populations.

Conflict of Interest

Not available

Financial Support

Not available

References

- 1. Abera D, Mossie T. A review on pneumonic pasteurellosis in small ruminants, J App Ani Res. 2023;51(1):1-10.
- 2. Brooks KMS. Pasteurellosis of Sheep and Goats, MSD Manual (2022 edition); c2022.
- Chakraborty S, Kumar A, Tiwari R, Rahal A, Malik Y, Dhama K, *et al.* Advances in diagnosis of respiratory diseases of small ruminants. Vet Med Int. 2014, 1-16. https://doi.org/10.1155/2014/508304.
- Hussain R, Mahmood F, Hafiz Muhammad H, Siddique AB. Bacterial, PCR and clinico-pathological diagnosis of naturally occurring pneumonic pasteurellosis (mannheimiosis) during subtropical climate in sheep. Micro patho. 2017;112:176-181.
- 5. Kabeta T, Fikadu T, Zenebe T, Kebede G. Review on the Pneumonic Pasteurellosis of Cattle. Acad. J Anim. Diseases. 2015;4(3):177-184.
- Kahsa YT. Review on the Pneumonic Pasteurellosis of Cattle in Ethiopia. Int. J Adv. Res. Biol. Sci. 2022;9(5):39-50.
- Reddy SP, Rao V, Rani LN, Subramanyam KV. Clinico-Diagnostic Studies On Bacterial Pneumonia in Buffaloes. Buffalo Bulletin. 2018;37(3):329-342.
- 8. Malazdrewich CP, Thumbikat SK, Maheswaran. Protective effect of dexamethasone in experimental bovine pneumonic mannhemeiosis. Micro patho. 2004;36:227-236.
- Melaku T, Mestawot A, Nezif M, Garoma D. Ovine Pneumonic Pasteurellosis: A Review. Am-Euras. J. Sci. Res. 2019;14(4):64-76.

How to Cite This Article

Inbaraj C, Vivekanandhan R, Vinothraj S, Arun L, Ravi P, Senthilkumar G, *et al.* Diagnosis and management of pneumonic pasteurellosis in a sheep farm: A case study. International Journal of Veterinary Sciences and Animal Husbandry. 2024;9(3):362-363.

Creative Commons (CC) License

This is an open access journal, and articles are distributed under the terms of the Creative Commons Attribution-NonCommercial-ShareAlike 4.0 International (CC BY-NC-SA 4.0) License, which allows others to remix, tweak, and build upon the work non-commercially, as long as appropriate credit is given and the new creations are licensed under the identical terms.